

Total Joint Replacement of the Lumbar Spine: The Future of Motion Preservation

Jeffrey A. Goldstein, Pierce D. Nunley, Ahilan Sivaganesan, J. Alex Sielatycki, Anton Y. Jorgensen, Armen Khachatryan, S. Craig Humphreys, Jon E. Block, Scott D. Hodges, Louis J. Nel and Domagoj Coric

Int J Spine Surg 2025, 19 (S2) S45-S48

doi: <https://doi.org/10.14444/8746>

<https://www.ijssurgery.com/content/19/S2/S45>

This information is current as of April 16, 2025.

Email Alerts Receive free email-alerts when new articles cite this article. Sign up at:
<http://ijssurgery.com/alerts>

Total Joint Replacement of the Lumbar Spine: The Future of Motion Preservation

JEFFREY A. GOLDSTEIN, MD¹; PIERCE D. NUNLEY, MD²; AHILAN SIVAGANESAN, MD³; J. ALEX SIELATYCKI, MD⁴; ANTON Y. JORGENSEN, MD⁵; ARMEN KHACHATRYAN, MD⁶; S. CRAIG HUMPHREYS, MD⁷; JON E. BLOCK, PhD⁸; SCOTT D. HODGES, DO⁹; LOUIS J. NEL, MD¹⁰; AND DOMAGOJ CORIC, MD¹¹

¹NYU Langone Orthopedic Hospital, New York, NY, USA; ²Spine Institute of Louisiana, Shreveport, LA, USA; ³Hospital for Special Surgery, Naples, FL, USA; ⁴Steamboat Orthopedic and Spine Institute, Steamboat Springs, CO, USA; ⁵Ortho San Antonio, San Antonio, TX, USA; ⁶The Disc Replacement Center, West Jordan, UT, USA; ⁷Kenai Spine, Soldotna, AK, USA; ⁸Independent Consultant, San Francisco, CA, USA; ⁹Spine, Chattanooga, TN, USA; ¹⁰Zuid Afrikaans Hospital, Pretoria, South Africa; ¹¹Carolina Neurosurgery and Spine Associates, Charlotte, NC, USA

Keywords: lumbar spine, joint replacement, Motus, spinal stenosis

HISTORICAL PERSPECTIVE

The implantation of the first motion-preserving artificial disc, the Charité, in the United States in 2000 sparked an enormous amount of enthusiasm among spine surgeons seeking an alternative to lumbar arthrodesis. In fact, the fervor for this new technology was so great that it precipitated the foundation of the Spine Arthroplasty Society (SAS) in the same year. Approval of this device by the US Food and Drug Administration in 2004 succeeded in also capturing the public's attention. A 2005 *New York Times* article entitled “For chronic back pain, surgery may not be best answer” editorialized that “Non-fusion technologies such as artificial discs represent a paradigm shift in the surgical treatment of degenerative spine problems.”¹ These were indeed heady times.

However, in the foreword to the enormous 791-page tome, *Motion Preservation Surgery of the Spine*, sponsored by SAS, Hansen A. Yuan (2007-2008 SAS president) penned these words of wisdom: “Although motion is not identical in degree at each level, it is also not the same in each of the 6 degrees of motion. Each anatomical region has a specific range and quality. Therefore, the preservation of motion is a daunting challenge for the scientists and surgeons.”² These cautionary statements turned out to be prescient, as clinical adoption of disc arthroplasty—particularly in the lumbar spine—faced significant headwinds and was hampered by regulatory bodies and reimbursement entities.³

While artificial disc replacement seemed to pose an advantage in preserving natural motion and avoiding the adjacent level degeneration associated with fusion, there has been a decreasing trend in the use of disc arthroplasty in the lumbar region as compared with a rising

trend within the cervical region.³ Although currently experiencing renewed popularity, the rate of lumbar disc replacement decreased by 85% from 2005 to 2017, while the rate of cervical disc replacement increased by approximately 800% during the same period according to the National Inpatient Sample database.⁴

LIMITATIONS OF LUMBAR DISC ARTHROPLASTY

The primary complication of concern with lumbar disc arthroplasty is the development of facet joint degeneration, occurring in up to 50% of failure cases.^{5,6} The increased risk of facet joint degeneration with disc arthroplasty is associated with sagittal imbalance caused by improper placement of the implant and removal of the anterior longitudinal ligament. Revision burden for lumbar artificial disc replacement rose by 400% from 2005 to 2013, owing to an initial enthusiasm for the relatively new procedure but also a significant spike in revisions in 2012.⁷ Additionally, the presence of various contraindications and specific patient eligibility criteria has limited candidacy for lumbar artificial disc replacement to as low as 5% of a surgeon's practice.⁸

As well intentioned as it was, in many ways, the introduction of lumbar disc arthroplasty into the surgical armamentarium was ahead of its time. In fact, it was only in 2024 that the National Center for Health Statistics issued specific International Classification of Diseases, 10th Revision, Clinical Modification diagnostic codes for lumbosacral discogenic pain associated with degenerative disc disease, an action spearheaded by the International Society for the Advancement of Spine Surgery.⁹ Additionally, in the ensuing 2 decades since the regulatory clearance of the Charité artificial

disc, there has been a growing appreciation of the shortcomings and pitfalls of lumbar fusion based on empirical evidence and real-world utilization.¹⁰ Even the most ardent supporter of arthrodesis as an effective surgical option believes that disruption of the natural kinetic chain by fusing multiple vertebrae together is not a desirable objective. Also, we have developed a far better understanding of the biomechanical influence of isolated anterior column disc replacement on the function and degeneration of the posterior facet joints, underscoring the anatomical and molecular interdependence of the entire motion segment.^{11–13}

IMPORTANCE OF THE 3-JOINT COMPLEX AND INTRODUCTION OF LUMBAR TOTAL JOINT REPLACEMENT

An acknowledgment of the fundamental structural nature of the 3-joint complex where the intervertebral disc and the 2 facet joints at a single spinal level work collectively as a solitary functional unit dates to the pioneering work of Kirkaldy-Willis and Yong-Hing.¹⁴ They postulated that degeneration or dysfunction in 1 of these joints can impact the others, leading to a cascade of degenerative changes across the entire complex, a concept referred to as the “Yong-Hing” model. Subsequent imaging studies of morphological changes across the 3-joint complex have borne out this hypothesis.¹⁵

Inspired by the clinical success of total joint replacement (TJR) procedures of the large synovial joints of the appendicular skeleton and armed with a keen awareness of the need to address the entirety of the 3-joint complex of the lumbar spine functional unit, TJR of the lumbar spine was conceived.¹⁶ Like other TJR procedures in the hip and knee, for example, this revolutionary procedure couples a complete lumbar motion segment reconstruction with the implantation of a motion-preserving device using a bilateral transforaminal lumbar interbody approach to access the disc space.¹⁷ The implant, MOTUS (3Spine, Chattanooga, TN, USA), is the result of a 20-year research and development effort with the primary objective of replacing the motion segment with a fully functional device optimized to restore the primary kinematic characteristics of the 3-joint complex (Figure 1).

TJR of the lumbar spine combines the clinical benefits of neural decompression with the maintenance of natural motion at the operative level with the implant functioning biomechanically as a new articulation for the resected disc and facets. Laminectomy, bilateral facet removal, and discectomy are used to achieve a



Figure 1. The MOTUS device (3Spine, Chattanooga, TN, USA).

wide central and bilateral decompression of the neural elements. The lateral annulus and anterior longitudinal ligament are preserved to maintain soft tissue tension, balance, and stability when disc height is restored. Additional surgical preparation includes a 3-column pedicle vertebral body osteotomy of the superior portion of the vertebral body and pedicle of the lower level to establish normal sagittal balance. The treated segment receives bilateral implants inserted along the axis of the pedicles, such that the midpoint of the implant is approximately 40% anterior to the posterior vertebral body which is consistent with the physiological center of rotation. Initial fixation is achieved by a keel and friction from a titanium plasma spray ingrowth surface at the implant/bone interface, as well as a retention screw in the caudal implant that passes obliquely through the pedicle and into the vertebral body of the caudal level. The flexion-extension motion of the disc and bilateral facet joints is reproduced by the device replacing all 3 joints of the lumbar motion segment (Figure 2).

The first human clinical experience with lumbar TJR was undertaken in 2007 with the implantation of 2 patients in South Africa.¹⁸ With 16 years of follow-up, there has been no resumption of symptoms, surgical revision, or evidence of degeneration or arthritic involvement at adjacent levels. Radiographic assessments, including computed tomography scan, magnetic resonance imaging, and plain radiographs taken in June 2023, displayed consistent and stable implant positioning, with no signs of implant wear, loosening, or failure. Both patients have been able to fully participate in all functions related to work, family, and recreation.

In a prospective clinical feasibility study, Sielatycki et al¹⁹ reported the 1-year clinical outcomes for a consecutive series of 52 TJR patients compared with a propensity-matched cohort of 156 transforaminal lumbar interbody fusion (TLIF) patients. Based on their analysis, the TJR group was significantly more likely to achieve clinically meaningful improvements in back function by Oswestry Disability Index, back pain, and leg pain than TLIF. For example, the patient acceptable symptom state defined as a 12-month Oswestry

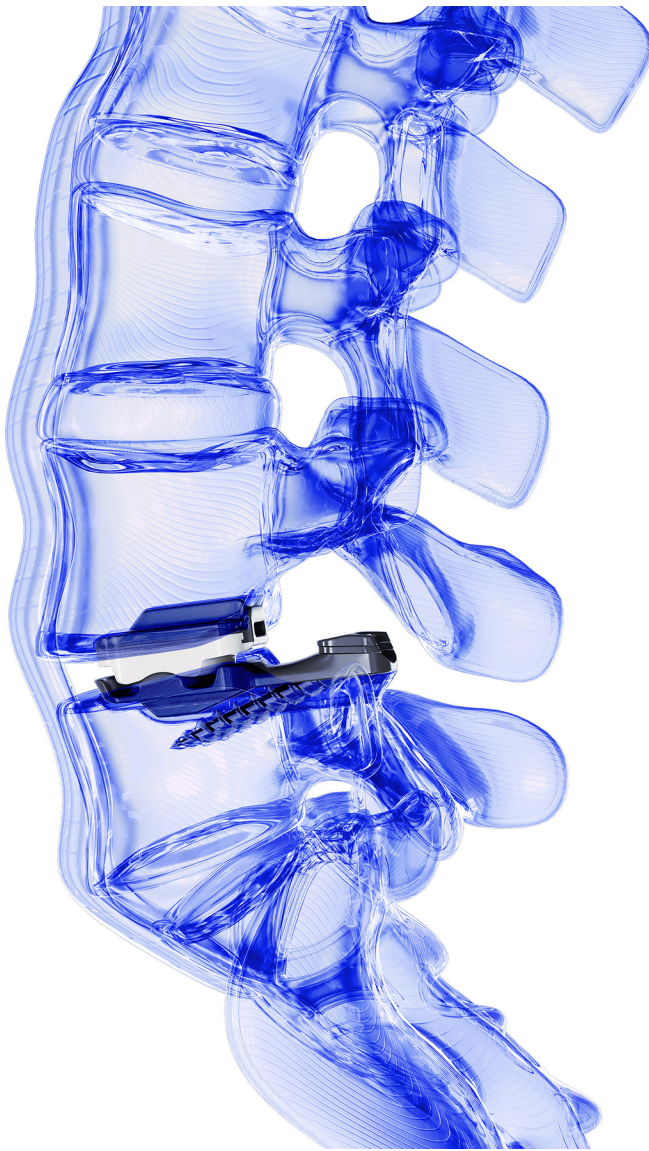

Figure 2. Lateral view rendering depicting total joint replacement at the L4/L5 vertebral level.

Disability Index value <20 and back and leg pain values <2 was achieved in 58% of TJR patients compared with 34% of TLIF patients ($P = 0.003$).

CONCLUSION: THE FUTURE OF MOTION PRESERVATION

TJR of the lumbar spine is unique in that it synergizes the advantages of disc and facet arthroplasty using a single implant system, enhancing precision and personalizing treatment pathways. Utilizing the standard posterior operative approach with TJR allows for direct decompression of the neural elements, which may broaden the population of patients who can benefit from the procedure. The safety and effectiveness of

TJR as an open surgical procedure are currently being investigated under an Investigational Device Exemption pivotal trial in the United States (ClinicalTrials.gov, NCT05438719). The procedural evolution of TJR to minimally invasive and endoscopic approaches is already under consideration. Lumbar TJR in many respects embodies the future of motion preservation. Coupled with the convergence of imaging, robotics, and artificial intelligence, TJR is positioned to continue the evolution of spine care, which is the core mission of the International Society for the Advancement of Spine Surgery. To determine the potential and accelerate the widespread clinical utilization of TJR, a concerted effort by surgeons, researchers, manufacturers, and regulatory bodies to generate and evaluate the evidence must be a singular goal.

REFERENCES

1. Foreman J. For chronic back pain, surgery may not be best answer. *New York Times*. Published online May 5, 2005. <https://www.nytimes.com/2005/05/05/health/for-chronic-back-pain-surgery-may-not-be-best-answer.html>.
2. Yuan. Foreword. In: Yue JJ, Bertagnoli R, McAfee PC, An HS, eds. *Motion Preservation Surgery of the Spine: Advanced Techniques and Controversies*. 1st ed. Philadelphia, PA: Saunders Elsevier; 2008:v. doi:10.1016/B978-1-4160-3994-5.10098-5
3. Eskandar T, Ahmed Z, Pan J, Agrawal DK. The decline of lumbar artificial disc replacement. *J Spine Res Surg*. 2024;6(3):86–92. doi:10.26502/fjsrs0078
4. Mills ES, Shelby T, Bouz GJ, Hah RJ, Wang JC, Alluri RK. A decreasing national trend in lumbar disc arthroplasty. *Global Spine J*. 2023;13(8):2271–2277. doi:10.1177/21925682221079571
5. Pettine K, Ryu R, Techy F. Why lumbar artificial disk replacements (LADRs) fail. *Clin Spine Surg*. 2017;30(6):E743–E747. doi:10.1097/BSD.0000000000000310
6. Rosen C, Kiester PD, Lee TQ. Lumbar disk replacement failures: review of 29 patients and rationale for revision. *Orthopedics*. 2009;32(8). doi:10.3928/01477447-20090624-08
7. Saifi C, Cazzulino A, Park C, et al. National trends for primary and revision lumbar disc arthroplasty throughout the United States. *Global Spine J*. 2018;8(2):172–177. doi:10.1177/2192568217726980
8. Chin KR. Epidemiology of indications and contraindications to total disc replacement in an academic practice. *Spine J*. 2007;7(4):392–398. doi:10.1016/j.spinee.2006.08.009
9. Lorio MP, Yuan HA, Beall DP, Block JE, Andersson GBJ. The role of ISASS in evolving the spine code landscape: lumbar discogenic pain receives specific ICD-10-CM code. *Int J Spine Surg*. 2024;18(4):353–354. doi:10.14444/8622
10. Mannion AF, Impellizzeri FM, Leunig M, et al. Eurospine 2017 full paper award: time to remove our rose-tinted spectacles: a candid appraisal of the relative success of surgery in over 4500 patients with degenerative disorders of the lumbar spine, hip or knee. *Eur Spine J*. 2018;27(4):778–788. doi:10.1007/s00586-018-5469-4
11. Fine N, Lively S, Séguin CA, Perruccio AV, Kapoor M, Rampersaud R. Intervertebral disc degeneration and osteoarthritis:

a common molecular disease spectrum. *Nat Rev Rheumatol*. 2023;19(3):136–152. doi:10.1038/s41584-022-00888-z

12. Grignon B, Roland J. Can the human intervertebral disc be compared to a diarthrodial joint? *Surg Radiol Anat*. 2000;22(2):101–105. doi:10.1007/s00276-000-0101-8

13. Shapiro IM, Vresilovic EJ, Risbud MV. Is the spinal motion segment a diarthrodial polyaxial joint: what a nice nucleus like you doing in a joint like this? *Bone*. 2012;50(3):771–776. doi:10.1016/j.bone.2011.12.004

14. Yong-Hing K, Kirkaldy-Willis WH. The pathophysiology of degenerative disease of the lumbar spine. *Orthop Clin North Am*. 1983;14(3):491–504.

15. Song Q, Liu X, Chen D-J, et al. Evaluation of MRI and CT parameters to analyze the correlation between disc and facet joint degeneration in the lumbar three-joint complex. *Medicine (Baltimore)*. 2019;98(40):e17336. doi:10.1097/MD.00000000000017336

16. Humphreys SC, Hodges SD, Sielatycki JA, Sivaganesan A, Block JE. Are we finally ready for total joint replacement of the spine? An extension of Charnley's vision. *Int J Spine Surg*. 2024;18(1):24–31. doi:10.14444/8538

17. Humphreys SC, J Nel L, Block JE, Hodges SD. Technical note on the role of Kambin's triangle in the evolution of total joint replacement of the lumbar spine. *Int J Spine Surg*. 2024;18(3):336–342. doi:10.14444/8611

18. Nel LJ, Humphreys SC, Sielatycki JA, Block JE, Hodges SD. Total joint replacement of the lumbar spine: report of the first two cases with 16 years of follow-up. *J Spine Surg*. 2024;10(3):583–589. doi:10.21037/jss-24-50

19. Alex Sielatycki J, Devin CJ, Pennings J, et al. A novel lumbar total joint replacement may be an improvement over fusion for degenerative lumbar conditions: a comparative analysis of patient-reported outcomes at one year. *Spine J*. 2021;21(5):829–840. doi:10.1016/j.spinee.2020.12.001

Funding: J.E.B. received financial support for the research, authorship, and/or publication of this article.

Declaration of Conflicting Interests: Jeffrey A. Goldstein reports a research grant from 3Spine, royalties/licenses from Globus Medical and Xtant, consulting fees from 3Spine and Globus

Medical, support for attending meetings from 3Spine, and participation on an advisory board from 3Spine. Pierce D. Nunley reports a research grant from Orthofix, and participation on an advisory board from 3Spine. Ahilan Sivaganesan reports no conflicts. J. Alex Sielatycki reports consulting fees from Synergy Spinal Solutions. Anton Y. Jorgensen reports consulting fees from SI-Bone. Armen Khachatryan reports research grants from 3Spine, SpineArt, and Synergy Spine Solutions; consulting fees from Highridge Medical; honoraria for lectures from Highridge Medical; and a board position from Dymicron. Jeffrey A. Goldstein, J. Alex Sielatycki, S. Craig Humphreys, and Scott D. Hodges have stock in 3Spine. Additionally, Scott D. Hodges is an employee of 3Spine. Jon E. Block reports consulting fees from 3Spine and participation on an advisory board from 3Spine. Louis J. Nel reports no conflicts. Domagoj Coric reports royalties/licenses from Spine Wave, Acellus, Medtronic, and Globus; consulting fees from Spine Wave, Medtronic, and Globus; payment/honoraria from Spinal Elements; support for attending meetings/travel from Spinal Elements, Medtronic, and Globus; serving on the AANS Board of Delegates; and stock/stock options for Spine Wave, Premia Spine, and 3Spine.

Corresponding Author: Jon E. Block, 2210 Jackson St, Suite 401, San Francisco, CA 94115, USA; jb@drjonblock.com

Published 28 March 2025

Copyright © 2025 ISASS. The IJSS is an open access journal following the Creative Commons Licensing Agreement CC BY-NC-ND. To learn more or order reprints, visit <http://ijssurgery.com>.